

ಶ್ರೀ ದಾರುಕ ಕ್ಲಿನಿಕ್

**SRI DARUKA CLINIC**

Behind Gandhi Nagar Market, Near Post Office,  
Link Road, 2nd Cross, Gandhi Nagar, BALLARI - 583 103.



**Dr. Veerendrakumar C.M & Associates**

MD, DNB  
Consultant Obstetrician, Gynecologist &  
Laparoscopic Surgeon

Consultation for: High Risk pregnancy, Male, Female Infertility, Hysteroscopic & Laparoscopic Surgery

AFSA D/O Gause  
16y/F unmarried

Date - 02 APR 2026

INCOM 31

WT - 40.6 Kg

MC-regular

Jp - 20K8  
ballc

clo @ side

pain abd

BP 100/60 mmHg

PIA soft

K/clo pancreatitis

USG-14/2/26

- splenomegaly

- moderate pelvis free  
fluid

- Altered echotexture  
of pancreas

Suggested Se amylase

9 Lipase

2 @ PPBS transferred  
in Jan 26.

21/3/26

Hb - 10

platelet - 2.67

CRP - 83.6

ALP - 219

Adv. case 1  
000139

- Inj Diclofenac

- 31/1/26

Iron - 12

Saturn - 4

Ferritin - 3.88

TOKENS WILL NOT BE ISSUED OVER THE PHONE

TOKEN TIMINGS : OUT STATION 9-30 to 10-30 am, Bellary - 4-30 to 5-30 pm CONSULTATION WITH PRIOR APPOINTMENT ONLY, e-mail : sridarukaclinic@gmail.com  
CONTACT : 95132 55733, 08392 - 255733, FOR EMERGENCY : 99862 76885, 1 SATURDAY EVENING AND SUNDAY - NO CONSULTATION

# ANANDA DIAGNOSTIC CENTRE



EA Unit of ANANDA CT SCAN & Diagnostic Centre  
Near Gandhinagar Market, Moka Road, Ballari - 582 001  
Ph : 08192-257991, Cell : 91197 541991

Patient Name: AFSA	Date of billing: 03/04/2026	Date of Report: 03/04/2026
Sex: Female Age: 16 Yrs	Patient's ID. No:	
Address:	REF. By. DR. C M VEERENDRA KUMAR MD	

## ULTRASOUND OF ABDOMEN

**LIVER:** Normal in size and normal in echotexture.  
No e/o focal mass lesion is seen. Intrahepatic biliary radicles are not dilated.  
Portal vein: Is normal in caliber.  
E/o thrombus in the portal vein near the confluence.  
CBD is normal.

**GALL BLADDER:** Well distended. Wall is normal.  
No e/o calculi / cholecystitis.

**SPLEEN:** Is moderately enlarged, measures: 17.5cm  
No focal lesion is seen.  
E/o thrombus in the splenic vein with absent flow.

**PANCREAS:** Normal in size.  
Echotexture is altered.  
No e/o calculi / focal mass / pseudocyst / ductal dilatation.  
Pancreatic duct is not dilated.

**KIDNEYS:** Both the kidneys are normal in size and echotexture.  
No e/o hydronephrosis / calculi  
Rt. Kidney: measures: 97 \* 36 \* 14mm  
Lt. Kidney: measures: 106 \* 40 \* 17mm

**URINARY BLADDER:** Well filled. Wall is normal.  
No e/o calculi / growth.  
No e/o significant residual urine

**UTERUS:** Anteverted, measures: 57 \* 26 \* 37mm.  
Myometrial echotexture is normal.  
No e/o focal mass seen. Endometrium is normal.  
Endometrial thickness: 5mm

**OVARIES:** Both the ovaries are normal in size and echotexture

E/o minimal ascites.  
E/o SMV thrombus.  
Bowel walls are edematous.  
Both the parametria are free. No e/o lymphadenopathy.  
Multiple porto - systemic collaterals are seen.

**RIF:** Normal. No obvious e/o thickened appendix.

- IMPRESSION:** - Portal vein, splenic vein and SMV thrombosis  
- Splenomegaly  
- Porto - systemic collaterals  
- Ascites  
- Chronic pancreatitis

Sug: Clinico biochemical correlation

DR. GOVIND REDDY, M.D. DR. ANITHA REDDY DR. SHAMBU  
CONSULTANT RADIOLOGIST CONSULTANT RADIOLOGIST CONSULTANT RADIOLOGIST

STATE OF THE ART 128 SLICE CT IN BALLARI.

Length: 0.869 cm  
X Depth: 0.24 cm

# JANA DIAGNOSTIC CENTRE

IS UNIT of ANEARA CT SCAN & Diagnostic Centre  
Near Gundlupeta Market, Moka Road, Ballari - 580 018  
Ph - 08243-217091, Cell - 98497 58288

Patient Name: AFSA	Date of billing: 03/04/2026	Date of Report: 03/04/2026
Sex: Female Age: 16 Yrs	Patient's ID. No:	
Address:	REF. By. DR. C M VEERENDRA KUMAR MD	

## ULTRASOUND OF ABDOMEN

- LIVER:** Normal in size and normal in echotexture.  
No e/o focal mass lesion is seen. Intrahepatic biliary radicles are not dilated.  
Portal vein: Is normal in caliber.  
E/o thrombus in the portal vein near the confluence.  
CBD is normal.
- GALL BLADDER:** Well distended. Wall is normal.  
No e/o calculi / cholecystitis.
- SPLEEN:** Is moderately enlarged, measures: 17.5cm  
No focal lesion is seen.  
E/o thrombus in the splenic vein with absent flow.
- PANCREAS:** Normal in size.  
Echotexture is altered.  
No e/o calculi / focal mass / pseudocyst / ductal dilatation.  
Pancreatic duct is not dilated.
- KIDNEYS:** Both the kidneys are normal in size and echotexture.  
No e/o hydronephrosis / calculi  
Rt. Kidney: measures: 97 \* 36 \* 14mm  
Lt. Kidney: measures: 106 \* 40 \* 17mm
- URINARY BLADDER:** Well filled. Wall is normal.  
No e/o calculi / growth.  
No e/o significant residual urine
- UTERUS:** Anteverted, measures: 57 \* 26 \* 37mm.  
Myometrial echotexture is normal.  
No e/o focal mass seen. Endometrium is normal.  
Endometrial thickness: 5mm
- OVARIES:** Both the ovaries are normal in size and echotexture
- E/o minimal ascites.  
E/o SMV thrombus.  
Bowel walls are edematous.  
Both the parametria are free. No e/o lymphadenopathy.  
Multiple porto - systemic collaterals are seen.

**RIF:** Normal. No obvious e/o thickened appendix.

- IMPRESSION:** - Portal vein, splenic vein and SMV thrombosis  
- Splenomegaly  
- Porto - systemic collaterals  
- Ascites  
- Chronic pancreatitis

Sug: Clinico biochemical correlation

DR. GOVIND REDDY, M.D. DR. ANITHA REDDY DR. SHAMBU  
CONSULTANT RADIOLOGIST CONSULTANT RADIOLOGIST CONSULTANT RADIOLOGIST

STATE OF THE ART 128 SLICE CT IN BALLARI.

20 10 \*  
+ Length: 0.009 cm  
X Depth: 0.51 cm

Details

Vacuum  Forceps

Notes



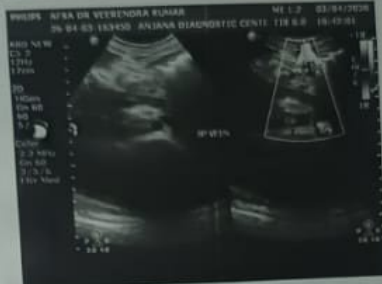

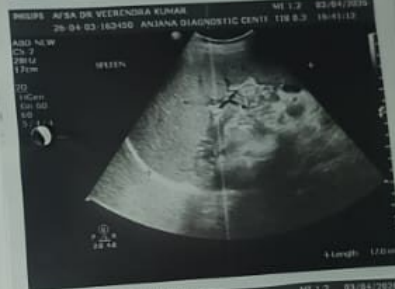

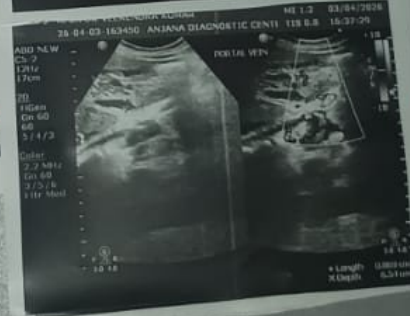

TOKEN  
CON

Dr. Veerendrakumar C.M & Associates

Consultant Obstetrician, Gynaecologist & Laparoscopic Surgeon

Gynaecology, Hysteroscopy & Laparoscopic Surgery

Date: 02 APR 2020

TUS 00131

Weight - 40.6 kg

Jy. 2020  
back

side

bd

bid

USA-14/2/26

- splenomegaly
- moderate pelvic free fluid
- Altered echotexture of pancreas.
- Suggested Severe acute pancreatitis

#1  
00139

①

- 31/1/26

Ilon - 12

Satnah - 4

Fellah - 3-8

FOR THE PHONE

PRIOR APPOINTMENT ONLY, e-mail: vdrakumar@anjanadiagnosticcenter.com  
TUESDAY EVENING AND SUNDAY - NO CONSULTATIONS